





Heart Disease is a Killer

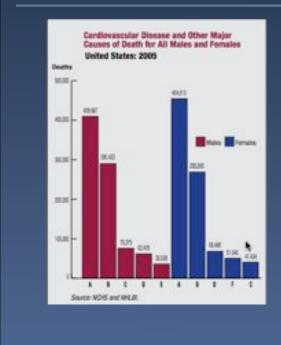

Males	
CVD+Congenital Cardiovascular Defects Cancer Accidents Chronic Lower Respiratory Disease Diabetes	ABCDE
Females	
Females CVD+Congenital Cardiovascular Defects	A
	AB
CVD+Congenital Cardiovascular Defects	
CVD+Congenital Cardiovascular Defects Cancer	B



Case Study 5





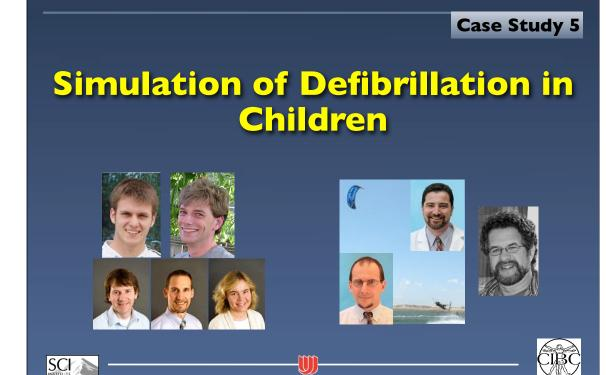

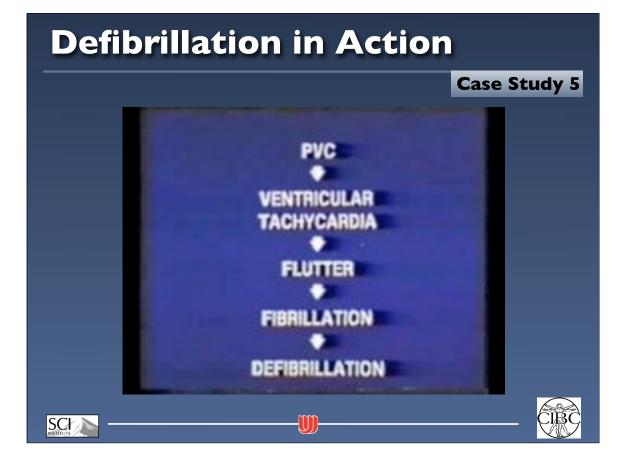

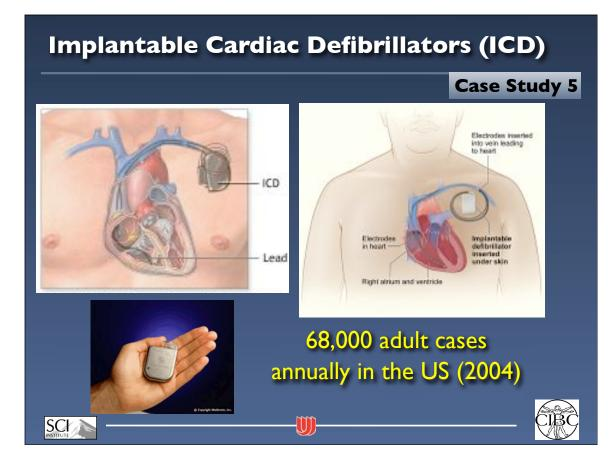

<section-header><section-header><section-header><complex-block><image><image><image><image><image>

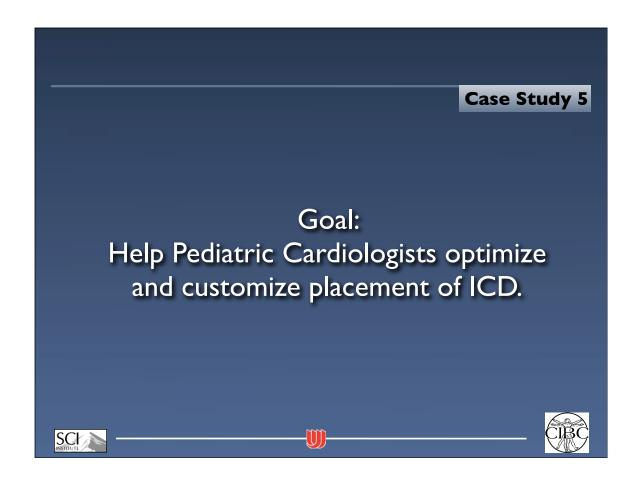

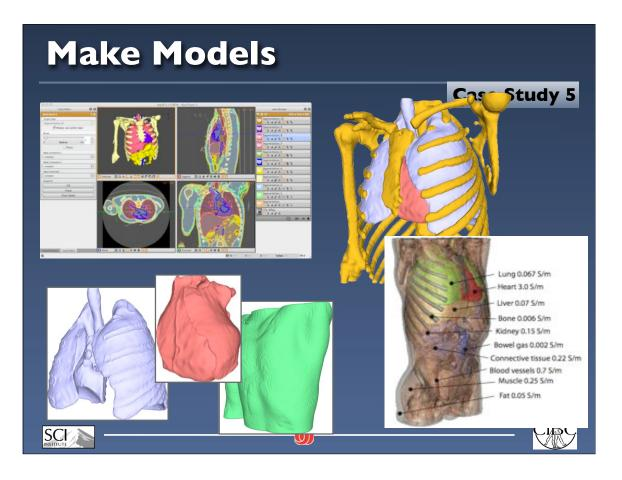

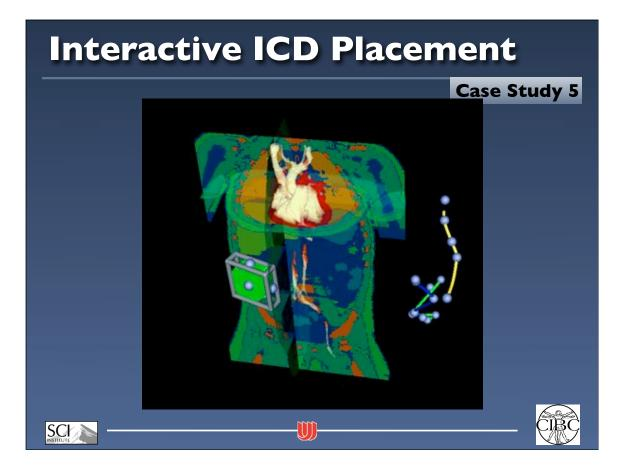



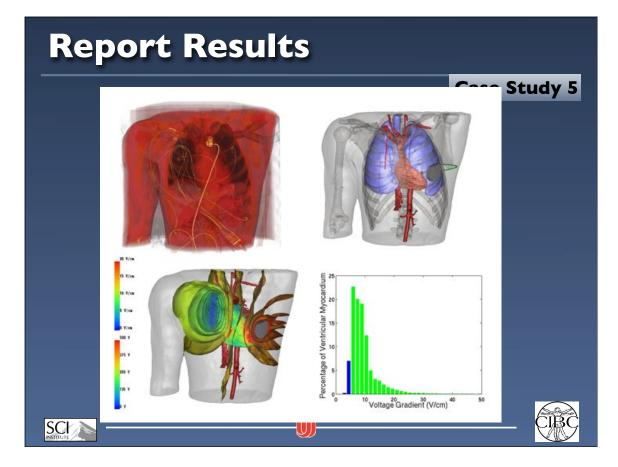

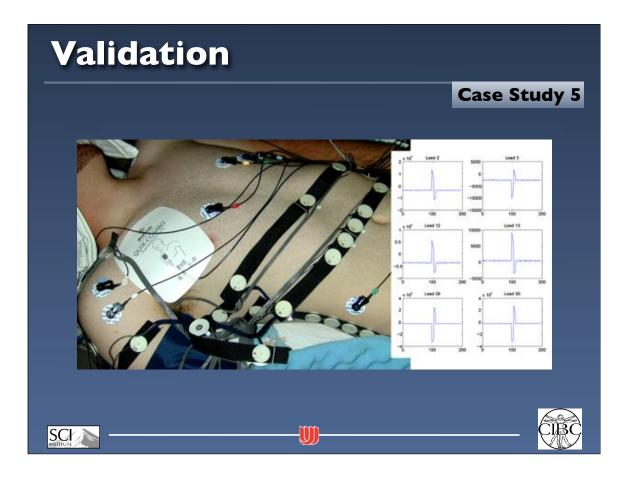

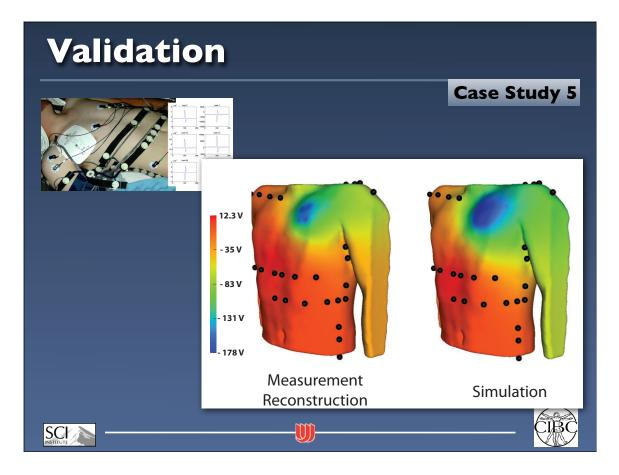

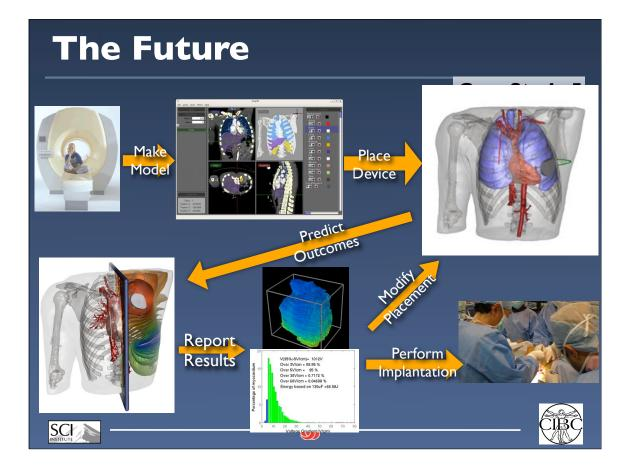

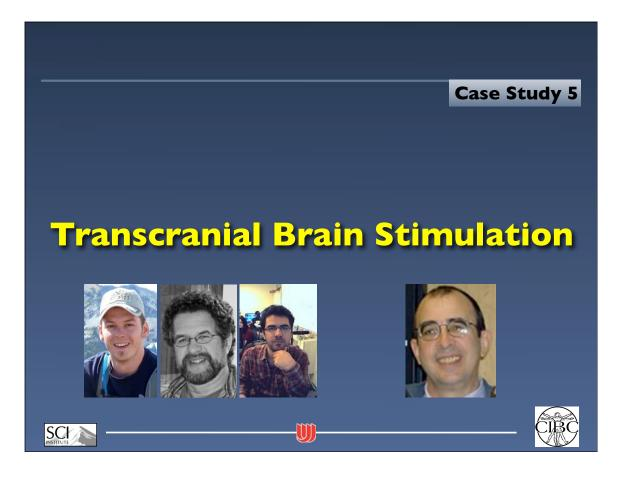

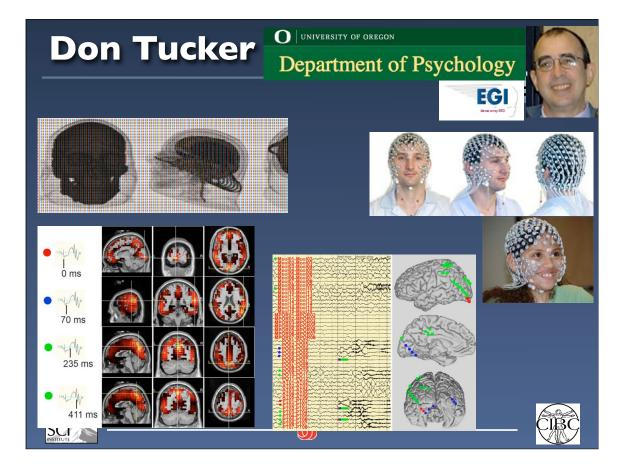

"Faradization"

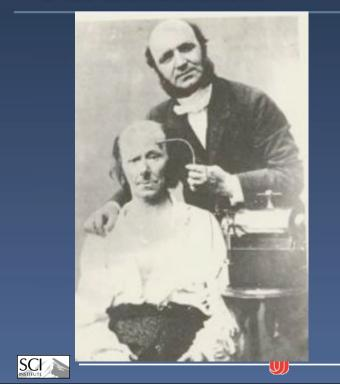

Case Study 5

Duchenne de Boulogne (1806-1875)



Transcranial Stimulation: Beginnings



Case Study 5

Sylvanus P.Thompson, 1910



Transcranial Stimulation: Modern Era

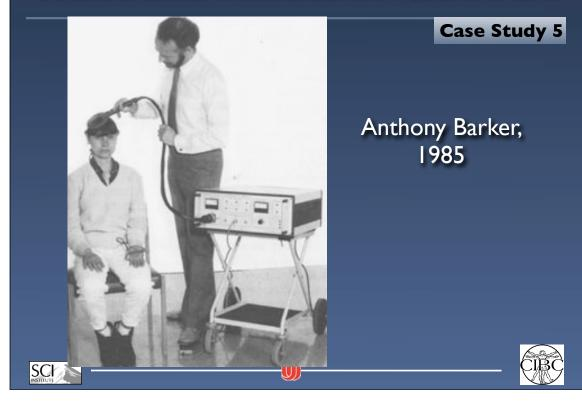

Stimulation Approaches













